

Title: Brain choline concentration: early quantitative marker of ischemia and infarct expansion?

B Karaszewski^{1,2,3}, MD (e-mail: bartosz@karaszewski.org)

RGR Thomas^{1,2}, MRCP (e-mail: ralph.thomas@nhs.net)

FM Chappell¹, PhD (e-mail: francesca.chappell@ed.ac.uk)

PA Armitage^{1,2}, PhD (e-mail: paul.armitage@ed.ac.uk)

TK Carpenter^{1,2}, PhD (e-mail: trevor.carpenter@ed.ac.uk)

GKS Lymer^{1,2}, PhD (e-mail: katherine.lymer@ed.ac.uk)

MS Dennis², MD (e-mail: martin.dennis@ed.ac.uk)

I Marshall^{1,4}, PhD (e-mail: ian.marshall@ed.ac.uk)

JM Wardlaw^{1,2}, FRCR (e-mail: Joanna.Wardlaw@ed.ac.uk)

¹SFC Brain Imaging Research Centre, SINAPSE Collaboration,

²Division of Clinical Neurosciences, University of Edinburgh, UK

³Department of Neurology of Adults, Medical University of Gdansk, Poland

⁴Medical Physics & Medical Engineering, Medical & Radiological Sciences, University of Edinburgh, UK

Correspondence: Bartosz Karaszewski, MD, PhD

SFC Brain Imaging Research Centre, [SINAPSE Collaboration](#), Division of Clinical

Neurosciences, The University of Edinburgh, Western General Hospital,

Crewe Road, Edinburgh EH4 2XU, UK

Tel.: +44 – 1315372943, Fax: +44 - 1313325150

E-mail: bartosz@karaszewski.org

Number of words (not including abstract, figure legends, table legends, references,

acknowledgements): 2994; **Number of words in the abstract:** 250; **Number of characters in the**

title: 89; **Number of references:** 32; **Number of tables:** 0; **Number of figures:** 4

Deleted: 3074

Deleted: 1

Key words (search terms): stroke & infarction [6], penumbra [non], brain

metabolism, magnetic resonance [120] spectroscopy, prognosis [17]

Disclosure:

Dr Karaszewski received personal fellowships from The Foundation for Polish Science (May 2008 –

April 2009), The International Brain Research Organization (November 2007 – April 2008), was

funded by The Stroke Association (TSA 2006/11; September 2007 – October 2007), received

conference travel grants from The European Federation of Neurological Societies and awards for

scientific achievements from non-commercial bodies. Dr Thomas was funded by The Stroke

Association (TSA 2006/11; June 2007 – June 2009; extension until Sept 2010). Professors Wardlaw,

Dennis, Marshall (and two other researchers) received The Stroke Association grant (“Brain and body

temperature after acute stroke”; over 24 months from 1st Sep 2007; Ref No: TSA 2006/11), Professor

Wardlaw and seven other researchers received Scottish Funding Council grant (“SINAPSE – Scottish

Imaging Network: A Platform for Scientific Excellence”; Aug 2007 – Aug 2012; pooling application from

the Universities of Aberdeen, Dundee, Edinburgh, Glasgow, St Andrews and Stirling). Professors

Wardlaw, Marshall, Dr Armitage and other researchers received The Row Fogo Trust grant

(“Research studies in stroke and other common brain diseases”, April 2001 to July 2009; extension

until 2012; Ref No: AD.ROW4.35, R35865). Dr Lymer and Dr Armitage (through the EDIKT project)

were supported by the Scottish Funding Council grant (“SINAPSE – Scottish Imaging Network: A

Platform for Scientific Excellence”; Aug 2007 – Aug 2012; pooling application from the Universities of

Aberdeen, Dundee, Edinburgh, Glasgow, St Andrews and Stirling). Drs Carpenter and Chappell have

no disclosures.

Deleted: from the

Deleted: grant

Deleted: from the

Deleted: grant

Funding:

The study was funded by the UK Stroke Association (ref TSA 2006/11). The Foundation for Polish

Science & The International Brain Research Organization (IBRO) to Dr Karaszewski (personal

fellowships); The Row Fogo Charitable Trust to Dr Armitage; The Scottish Funding Council through

the SINAPSE (Scottish Imaging Network – A Platform for Scientific Excellence) Collaboration to

Professor Wardlaw and Dr Lymer.

Abstract

Objective: Better prediction of tissue prognosis in acute stroke might improve treatment decisions. We hypothesized that there are metabolic ischemic disturbances measurable non-invasively by proton MR spectroscopy ($^1\text{HMRs}$) that occur earlier than any structural changes visible on diffusion tensor imaging (DTI), which may therefore serve for territorial identification of "tissue at risk". **Methods:** We performed multi-voxel $^1\text{HMRs}$ plus DTI within a maximum of 26 hours, and DTI at three-seven days, after ischemic stroke. We compared choline, lactate, NAA, creatine concentrations in normal-appearing voxels that became infarcted ("infarct expansion"), with normal-appearing voxels around the infarct that remained "healthy" ("non-expansion") on follow-up DTI. Each "infarct expansion" voxel was additionally classified as either "complete infarct expansion" (infarcted tissue on follow-up DTI covered $\geq 50\%$ of the voxel) or "partial infarct expansion" ($< 50\%$ of voxel). **Results:** In 31 patients (NIHSS:0–28) there were 108 infarct "non-expansion" voxels and 113 infarct "expansion" voxels (of which 80 were "complete expansion" and 33 "partial expansion" voxels). Brain choline concentration increased for each change in expansion category from "non-expansion", via "partial expansion" to "complete expansion" (2423, 3843, 4158 i.u.; $p < 0.05$). Changes in lactate, NAA and creatine concentrations in expansion category were insignificant although for lactate there was a tendency to such association. **Conclusions:** Choline concentration measurable with $^1\text{HMRs}$ was elevated in peri-ischemic normal-appearing brain that became infarcted by three-seven days. The degree of elevation was associated with the amount of infarct expansion. $^1\text{HMRs}$ might identify DTI-normal appearing tissue at risk of conversion to infarction in early stroke.

Introduction

In clinical stroke practice, management decisions, including use of thrombolytic treatment, are based on physical examination, neuroimaging to exclude hemorrhage, and time from stroke onset to treatment, assuming that there is “tissue at risk” of infarction that could be salvaged. However, for some patients, very early time windows are already too late, while others may have salvageable tissue for many hours after stroke, making the time window alone too non-specific^{1,2}.

Deleted: e

Deleted: patients

Currently there is no reliable, sensitive and specific method for early non-invasive determination of tissue at risk: the mismatch between Diffusion- and Perfusion-

Deleted: Unfortunately, c

Weighted Imaging is still being evaluated¹⁻⁴, and there are no CSF or blood markers that diagnose stroke or predict prognosis reliably^{5,6}.

Deleted: (DWI/PWI mismatch)

We hypothesized that in acute ischemic stroke, metabolic disturbances could be measurable in ischemic tissue much earlier than any structural changes. If true,

Deleted: Previous studies suggested that in patients with ischemic stroke, Magnetic Resonance Spectroscopy (MRS) might be useful for estimating lesion and clinical progression by detecting altered metabolites concentrations within the lesion, e.g. elevated lactate while the N-acetyl aspartate (NAA) is still normal¹¹.

changes in brain metabolite concentrations in normal appearing tissue on diffusion

imaging outside the lesion soon after ischemic stroke measured with Magnetic

Resonance Spectroscopy (MRS)^{7,8} might predict the likelihood and direction of

Deleted: the

Deleted: measurement of brain

Deleted: ¹²Deleted: ¹³

further infarct expansion and hence prognosis. To test this hypothesis, we compared

concentrations of selected brain metabolites measured with MRS in the normal-

appearing tissue around the acute infarct as seen on Diffusion Tensor Imaging (DTI)

Deleted: that was normal

early after stroke that converted to infarction by three to seven days, with that which

Deleted: but

remained normal on DTI. The selection of metabolites for this study was based on

the assumptions that they should represent important elements in pathophysiological

pathways following acute stroke and that their concentrations are readily observable

Deleted: relatively

in a short scanning time.

Deleted: , thus not delaying interventions in clinical practice and, after potential improvement in currently available commercial MRS processing software, their measurements could be widely applicable in hospitals.

Methods

Patient Recruitment

Deleted: r

We prospectively recruited patients with acute ischemic stroke and without contraindications to Magnetic Resonance Imaging (MRI) admitted to our hospital acute stroke service. Each patient was carefully examined by a stroke physician who measured stroke severity using National Institutes of Health Stroke Scale (NIHSS) and determined stroke sub-type by the Oxfordshire Community Stroke Project (OCSP) classification⁹. Patients underwent MRI as soon as possible after stroke but within a maximum of 24 hours from onset. Follow-up MRI was performed at three to seven days after stroke. Onset was defined as the time when signs were first noticed by a patient, or symptoms first observed, or, if a patient awoke already having stroke symptoms, the time last known to be well.

Deleted: ¹⁴

Standard Protocol Approvals, Registrations, and Patient Consents

The study was approved by the Lothian Research Ethics Committee on human experimentation and written informed consent was obtained from the patients or assent from their relatives.

Diffusion and Spectroscopy Techniques

Deleted: Imaging

Deleted: s

Deleted: t

All MR data were obtained on a GE Signa HDX 1.5T (General Electric, Milwaukee, WI, USA) scanner with self-shielding gradients (33 mT/m maximum) and a 'birdcage' quadrature head coil. In each patient we performed axial T₂-weighted fast spin-echo and FLuid Attenuated Inversion Recovery (FLAIR) imaging, axial DWI and/or DTI, with field-of-view (FOV) 240x240 mm, 15 axial slices of thickness 5 mm, slice gap 1 mm, acquisition matrix 128x128, echo time 97.4 ms, repetition time 10 s and diffusion

Deleted: ,

sensitizing gradients with scalar b-values of 1000 s/mm² applied in six non-collinear directions, and Multi-voxel Point Resolved Spectroscopy (PRESS)-localized proton MRS (¹H MRS, FOV 320x320 mm, slice thickness 10 mm, acquisition matrix 24x24, echo time 145 ms and repetition time 1000 ms). DTI and ¹H MRS with FLAIR and T²* imaging were performed on admission, and DTI, FLAIR, and T²* at three-seven days after stroke. The ¹H MRS voxel grid was carefully centered on the slice showing the maximum ischemic lesion extent on DTI (Figures 1 and 2) and placed within brain to avoid contamination of the spectra by lipid signal from bone marrow or subcutaneous tissue, but to include as much as possible of the brain as possible. We used the scanner's standard three-pulse CHEMical Shift Selective (CHESS) water suppression and shimming, optimized on the slice of interest. Additional saturation bands were placed around the PRESS box to minimize lipid contamination. Each ¹H MRS data set took approximately nine minutes to acquire, and the data were effectively 'averaged' over this period. Bulk patient motion and eddy current-induced artifacts were removed from the DTI data using a three dimensional (3D) computational image alignment program to register the component echo-planar imaging volumes to the T₂-weighted volumes acquired with the DTI protocol. Maps of the average DTI signal were obtained from the six DTI images acquired for each slice.

Deleted:)

Deleted: ¹H

Deleted: magnetic resonance spectroscopy

Deleted: 3

Deleted: 7

Deleted: lesion and ipsilateral and contralateral

Spectroscopic images were interpolated to a 32x32 matrix yielding 1000 mm³ voxels and all processing was carried out on a voxel-by-voxel basis after setting the residual water signal in each voxel to a standard chemical shift of 4.70 ppm. All spectroscopic data were modelled in the time domain by five Gaussian components (corresponding to choline, creatine, N-acetyl aspartate, (NAA) and the lactate doublet) using the Advanced Method for Accurate Robust and Efficient Spectral Fitting (AMARES)

Deleted: containing compounds

algorithm within the Magnetic Resonance User Interface (MRUI) package

(<http://www.mrui.uab.es/mrui>). The data were transformed to spectra for display and visual quality control purposes.

Deleted: All spectra were inspected and discarded if judged to be of poor quality. Regular quality assurance checks were performed (including weekly spectroscopy quality assurance) with appropriate phantoms to ensure scanner stability.

Metabolite Concentrations

Choline, creatine, NAA and lactate were identified by their characteristic

Deleted: c

Deleted: N-acetyl aspartate (

Deleted:)

appearances at echo time 145 ms (Figure 1). Metabolite quantification took into

account coil loading (using the scanner's radiofrequency transmitter gain) and

receiver gain thus enabling inter-subject (and obviously intra-subject) comparison of

individual metabolite concentrations. Careful patient set-up ensured between subject

set-up reproducibility and good coil uniformity: we previously found that coil

uniformity is very good across an axial slice near the centre of the coil (data not

published). Our metabolite concentration unit was an 'institutional unit' (i.u.).

Deleted: quantification

Deleted: therefore in

Deleted: s

Deleted: We did not correct for T_1 and T_2 effects since measuring T_1 and T_2 relaxation times would make the scan sessions unacceptably long for severely ill patients.

Deleted: c

Deleted: e

Deleted: t

Deleted: m

Deleted: c

Deleted: magnetic resonance spectroscopy

Deleted: metabolites, clinical data and follow up imaging

Deleted: to

Tissue Classification and Estimation of Tissues' Metabolites' Concentrations

^1H MRS and DTI data were co-registered using an affine transformation. The multi-

voxel MRS grid was superimposed onto the admission DTI using software designed

in-house. The grid voxels on admission DTI were classified as falling on or outside

the acute DTI hyperintense ischemic lesion blind to all other information; then the

voxel grid was compared with the DTI lesion appearance at three-seven days to

identify voxels superimposed on tissue located outside the lesion that were normal

on admission and remained normal on follow-up, or voxels superimposed on tissue

located outside the lesion that were normal on admission but became hyperintense

on DTI at three-seven days, also blind to all other data. We used the diffusion image

Deleted: metabolite concentrations and

Deleted: clinical

Deleted: .

at three-seven days as an indication of infarct growth because at three-seven days

diffusion imaging usually mirrors the three-seven day T2 or FLAIR appearance¹⁰ and is easier to assess visually than the B0-T2 image. Although the three-seven day infarct extent is not the final infarct (because infarct evolution is generally considered to be complete by three months), it is a useful indicator of early lesion growth due to recruitment of early penumbral tissue into the infarct before other secondary events can influence infarct extent (e.g. recurrent stroke, hypotension).

Deleted: ⁵

Deleted:

Deleted: , and we had coregistered the follow-up diffusion to the baseline diffusion scans to correct for head movement.

The concentrations of choline, creatine, NAA and lactate from each voxel in the spectroscopy grid were extracted and compared between: 1) voxels on the admission DTI that appeared normal around the ischemic lesion, but that converted to infarction on the follow-up DTI ("infarct expansion" voxels) and 2) voxels on the admission DTI that appeared normal around the ischemic lesion, which remained "healthy" on the follow-up DTI ("non-expansion" voxels).

Deleted: N-acetyl aspartate

Deleted: /

Deleted: /

Additionally, each "infarct expansion" voxel was classified as either "complete infarct expansion" voxel (infarcted tissue on the follow-up DTI covered over 50% of each individual voxel) or "partial infarct expansion" voxel (infarcted tissue on the follow-up DTI covered less than 50% of each individual voxel); Figure 2. The subdivision was introduced to investigate whether the metabolite concentration measured early after stroke in peri-infarcted tissue can be used for estimating the magnitude of potential infarct expansion (quantitative analysis) in addition to making prognosis on infarct expansion on a "yes" or "no" basis.

Statistical Analysis

Deleted: a

We compared choline, creatine, NAA and lactate concentrations in "non-expansion" and "expansion" voxels using a linear mixed model. We tested the change in metabolite concentrations per change in expansion category: from "non-expansion",

via "partial expansion" (below 50% of each voxel), to "complete expansion" (over 50% of each voxel). We used the logarithmic transformations (log) of the metabolite concentrations rather than their raw values because the model fitted better when metabolite concentrations were linear.

Results

We recruited 31 patients (mean age: 74 years; range: 45-88) with acute ischemic stroke between December 2007 and March 2009 with admission and follow-up imaging. According to OCSF classification⁹ there were 11 TACS, 12 PACS, 5 LACS, 2 POCS, and 1 of undetermined subtype. The mean NIHSS was 10, median 7, range: 0-28. The mean time from stroke onset to admission MRI was 16.3 hours, median 17 hours, range four to 26 hours. Four patients underwent initial MRI by two hours beyond the designed 24 hours but were included in the analysis (decision taken blind to any information on the results) as the benefits (more reliable statistics in a larger cohort) outweighed the drawbacks. We identified 108 "non-expansion" voxels and 113 "expansion" voxels amongst which there were 80 "complete expansion" voxels and 33 "partial expansion" voxels. Amid 31 patients there were 27 with at least one "non-expansion" voxel and 20 with one or more "expansion" voxels. Among five patients classified as LACS on admission, definite lesion growth was observed in three using our voxel classification.

Deleted: ¹⁴

Choline

Mean brain choline concentration in "healthy-looking" voxels on initial DTI that converted to infarction on the follow-up DTI ("expansion" voxels) was higher than in DTI tissues immediately outside the lesion which remained "healthy-looking" on the

follow-up DTI (“non-expansion” voxels; Figure 3); the log of the choline concentration increased by 0.48 units (95% CI 0.0069, 0.95) for each change in expansion category from the baseline of “non-expansion”, through “partial” to “complete” expansion, ($p=0.047$; Figure 3).

Lactate

Although lactate concentration was highest in “complete expansion” voxels and lowest in “non-expansion” voxels (“complete expansion”: 1078; “partial expansion”: 962; “non-expansion”: 654 i.u.), the change in tissue lactate concentration with “expansion” category was not significant (Figure 4).

N-acetyl Aspartate

Deleted: a

There was no difference in NAA concentration in “expansion” versus “non-expansion” voxels ($p=0.60$; Figure 4).

Creatine

There was no difference in creatine concentration in “expansion” versus “non-expansion” voxels ($p=0.13$; Figure 4).

Discussion

We found that choline concentration measured by ^1H MRS in DTI-normal appearing tissue located around the ischemic lesion within the first 26 hours from stroke onset was elevated in those voxels that became infarcted on DTI within the next few days. Moreover, the degree of ischemic expansion was associated with the degree of elevation of choline concentration. Further studies are required to determine whether

choline concentration is a reliable, sensitive or specific measure for predicting infarct growth, including identification of the potential threshold values, and therefore could be used to support treatment decisions in routine practice.

We speculated that metabolite concentrations might have prognostic value because some metabolic products are pathophysiologically likely to mirror cellular

sufficiency/insufficiency at the time of imaging. This is in contrast to other approaches to detect “tissue at risk”, for example perfusion imaging (including DWI/PWI mismatch), which gives an indirect estimate of tissue state by extrapolating from

blood flow levels^{11,12}

Deleted: ⁹

Deleted: ⁶

Hypothetically, in ischemic stroke patients, thrombolytic treatment might be considered over six hours from onset if there was still a high probability of further lesion expansion and if this could be assessed reliably and non-invasively on admission. However, as this is only speculative at this stage, further studies are required involving prospective ¹HMRS metabolite measurement in acute ischemic stroke with clinical characteristics, ideally in patients treated with tissue plasminogen activator (tPA). Importantly, the time needed to obtain ¹HMRS data seems acceptable in clinical setting as it takes not longer than ten minutes (much less in some circumstances). Although currently our approach demands specialist off line image processing, all MR manufacturers now provide MRS processing software on console, which could be used in routine practice enabling results to be obtained within reasonable time after MRI.

Several previous studies assessed metabolite concentrations measured by MRS to

predict final infarct size, clinical deficit or functional outcome¹¹⁻¹⁶. However, with few

exceptions^{11,12,16} they mainly focused on metabolites s measured within the lesion

core. In our study we prospectively investigated associations between metabolic

Deleted: ⁸

Deleted: ^{0,16,17}

Deleted: ⁹

Deleted: ⁶

Deleted: ⁷

Deleted: estimates from

Deleted: to explore the association between the metabolism in the stroke lesion and general prognosis of the lesion

disturbances in anatomically normal peri-infarct tissue (on DTI) and future qualitative and quantitative ischemic changes on DTI in the same tissue. This approach might allow determination of the anatomical direction of lesion expansion, estimate prognosis for a particular brain region, or possibly predict the magnitude of future ischemic changes (“partial” or “complete” expansion).

We selected lactate, NAA, choline and creatine because their concentrations are readily observable in a relatively short scanning time using a widely available MRS technique. The short scanning time is important in managing severely ill stroke patients as it does not significantly delay interventions in clinical practice^{7,8}.

Deleted: For this study w

Deleted: -acetyl aspartate

Deleted: ¹²Deleted: ¹³

Concentrations of other metabolites measurable with longer scanning sessions (such as glutamate) might be of support in estimating “penumbra” but are currently much more difficult to measure reliably in clinical practice, although their utility for this approach should be also investigated in the future.

Previous studies on choline pathophysiology in the brain showed that mild hypoxia significantly increased cerebral choline levels¹⁷ and its concentration decreased within days of ischemia-induced membrane rupture¹⁸. The effect of mild hypoxia would be consistent with choline concentration being highest in the tissue which became infarcted, as in our results, although it is unlikely that membrane rupture would fit with our results as this is usually a late occurrence in established infarction

Deleted: ⁸Deleted: ⁹

when the lesion would be clearly visible on DTI, not in normal-appearing tissue. The hypotheses that might explain our finding of elevated choline and progression of penumbral tissue to infarction include upregulation of genes for enzymes responsible for metabolism of free choline, phosphatidylcholine (PC; a compound containing 95% of the total pool of body choline), phosphocholine or CDP-choline (intermediates towards PC synthesis), such as CTP:phosphocholine cytidyltransferase, or body

Deleted:

choline redistribution for the benefit of the ischemic brain¹⁹. These mechanisms might stimulate and enable neurite branching or stabilization of neurolemma, and thus promote tissue salvage¹⁹. Alternatively, patients whose ischemic lesion grew might have had lower brain choline concentrations before stroke, and therefore their brains' cells were prone to quicker membrane destabilization and thus to infarction.

Deleted: s'

We recently showed that choline is not a "stable" metabolite in acute stroke lesions, but changes with time after stroke²⁰. This questioned the commonly regarded potential of choline to serve as a denominator for other metabolite concentration measurements, which may perhaps be the main reason for missing it as a marker of tissue at risk of infarction in its own right. Future studies are needed to explain the pathophysiological background of elevated choline concentration early after acute ischemia prior to any structural changes in the brain on DTI.

Deleted: ²⁰

The increase in lactate concentration is the net effect of its overproduction, impaired utilization and decreased washout in ischemic brain and might correlate with oxygen

deprivation^{8,12,21-24}. In stroke patients, lactate concentration is the highest in the lesion core, and then in the penumbral tissue as defined by DWI/PWI mismatch^{11,12} or in a rim of normal tissue on DTI immediately outside the lesion⁸. In previous studies^{11,12} lactate correlated with the apparent diffusion co-efficient (ADC) and perfusion values but not NAA, thus confirming that all of these measures are markers of the presence of ischemia though not necessarily of tissue fate. In our cohort, brain lactate concentration increased from "non-expansion" through "partial expansion", to "complete expansion" tissue but the differences were not significant. Therefore a larger study is needed to properly assess the role of lactate in prediction of future infarction.

Deleted: ⁹Deleted: ¹³Deleted: ¹⁻Deleted: ⁴Deleted: ⁹Deleted: ⁶Deleted: ¹³Deleted: ⁹Deleted: ⁶

Deleted: parameters

NAA, a compound nearly exclusively localised in adult neurons decreases in ischemic stroke, the level of reduction being related to the severity of ischemia^{12,14,25-30}. It is considered as a marker of neuronal death but also of tissue dysfunction^{26,27}. However, in agreement with previous studies¹², we found that NAA concentration did not identify “active penumbra” in acute stroke. This is explainable physiologically because our metabolite measurements were performed when all analysed tissues were radiologically normal on DTI, prior to neuronal death. These results are also consistent with previous findings showing that although NAA was decreased in the lesion core, its concentration remained normal outside the visible infarct in penumbral

Deleted: -acetyl aspartate

Deleted: ⁹

Deleted: ,

Deleted: ⁵Deleted: ²⁹Deleted: ⁵Deleted: ⁶Deleted: as in other studies⁹,

Deleted: our data revealed

Deleted: s, so they had not yet lost their structural compounds

tissue^{11,12,16,25,28-30}. We had hypothesized that decreased brain concentrations of creatine might be associated with conversion to infarction because creatine inhibits caspase-mediated neuronal death^{31,32}. However, we did not find that ¹HMRS-measured creatine concentrations identified “tissue at risk”, which might also question its putative neuroprotective role^{31,32}.

Deleted: ⁹Deleted: ¹¹Deleted: ^{16,17}Deleted: ⁷Deleted: ²⁹

Deleted: it

Deleted: ³⁰Deleted: ³Deleted: ¹Deleted: ³⁰Deleted: ³Deleted: ¹

Deleted: Larger studies are needed to confirm these results, preferably including patients treated with tPA.

This study has several limitations. We were only able to recruit and repeat imaging on 31 subjects, a relatively small patient cohort. We have not compared metabolite concentrations with cerebral perfusion data which might be helpful to explain the pathophysiology background for some of our results. For example, elevated lactate in normal appearing voxels immediately outside the infarct would be consistent with a perfusion deficit (i.e. DWI/PWI mismatch) as in previous studies^{12,14}.

Deleted: ⁹Deleted: ⁰

Deleted: However, the primary aim of the present study was to propose a qualitative and quantitative measure for predicting infarct expansion rather than investigate the pathophysiological background of the results.

Deleted: , but f

We compared the images from different time points voxel-by-voxel manually, a time-consuming and demanding procedure, and in some patients we did not manage to obtain identical admission and follow-up brain sections. Future developments might automate this procedure to better compensate for differences in head placement and

image location, between visits. We did not divide patients according to the time from stroke onset to imaging, and this may have influenced the results as tissue

Deleted: s

biochemical processes are much more dynamic than changes in structure. However, any subdivision of a 31-subject cohort would not produce reliable statistics.

Deleted: al

Deleted: parameters

Additionally, the method for determining “tissue at risk” should be usable at any time from stroke onset. On the other hand, there might be different ranges of brain metabolite concentrations indicating the likelihood of conversion to infarction at different time points from stroke. Finally, the *in vivo* ¹HMRS has several physical

Deleted: following one of the main aims of the project,

Deleted: ation of

limitations, as listed and discussed in detail previously⁸.

Deleted: 13

Acknowledgements

The imaging was performed in the SFC Brain Imaging Research Centre (www.sbirc.ed.ac.uk), University of Edinburgh, UK, a centre in the SINAPSE Collaboration (Scottish Imaging Network, A Platform for Scientific Excellence, www.sinapse.ac.uk). We gratefully acknowledge funding from The Stroke Association (ref TSA 2006/11, study organisation, imaging and data analysis), The Foundation for Polish Science & The International Brain Research Organization (IBRO) to Dr Karaszewski (personal fellowships), The Row Fogo Charitable Trust (Dr Armitage), and the Scottish Funding Council through the SINAPSE Collaboration (J Wardlaw, K Lymer, scanning infrastructure and quality assurance).

References

1. Davis SM, Donnan GA. Using mismatch on MRI to select thrombolytic responders: an attractive hypothesis awaiting confirmation. *Stroke* 2005;36:1106–1107.

2. Hand PJ, Wardlaw JM, Rivers CS, et al. MR diffusion-weighted imaging and outcome prediction after ischemic stroke. *Neurology* 2006;66:1159–1163.
3. Kidwell CS, Saver JL, Mattiello J, et al. Thrombolytic reversal of acute human cerebral ischemic injury shown by diffusion/ perfusion magnetic resonance imaging. *Ann Neurol* 2000;47:462–469.
4. Bandera E, Botteri M, Minelli C, Sutton A, Abrams KR, Latronico N. Cerebral blood flow threshold of ischemic penumbra and infarct core in acute ischemic stroke. A systematic review. *Stroke* 2006;37:1334–1339.
5. Whiteley W, Chong WL, Sengupta A, Sandercock P. Blood markers for the prognosis of ischemic stroke: a systematic review. *Stroke* 2009;40:e380–e389.
6. Whiteley W, Tseng MC, Sandercock P. Blood biomarkers in the diagnosis of ischemic stroke: a systematic review. *Stroke* 2008;39:2902–2909.

7. Karaszewski B, Wardlaw JM, Marshall I, et al. Measurement of brain temperature with magnetic resonance spectroscopy in acute ischemic stroke. *Ann Neurol* 2006;60:438–446.

8. Karaszewski B, Wardlaw JM, Marshall I, et al. Early brain temperature elevation and anaerobic metabolism in human acute ischaemic stroke. *Brain* 2009;132:955–964.

9. Bamford J, Sandercock P, Dennis M, Burn J, Warlow C. Classification and natural history of clinically identifiable subtypes of cerebral infarction. *Lancet* 1991;337:1521–1526.

10. Harris AD, Coutts SB, Frayne R. Diffusion and perfusion MR imaging of acute ischemic stroke. *Magn Reson Imaging Clin N Am* 2009;17:291-313.

Deleted: 7. Parsons MW, Barber PA, Desmond PM, et al. Acute hyperglycemia adversely affects stroke outcome: a magnetic resonance imaging and spectroscopy study. *Ann Neurol* 2002;52:20–28.¶
8. Parsons MW, Li T, Barber PA, et al. Combined (1)H MR spectroscopy and diffusion-weighted MRI improves the prediction of stroke outcome. *Neurology* 2000;55:498–505.¶
9. Cvorovic V, Wardlaw JM, Marshall I, et al. Associations between diffusion and perfusion parameters, N-acetyl aspartate, and lactate in acute ischemic stroke. *Stroke* 2009;40:767–772.¶
10. Wardlaw JM, Marshall I, Wild J, Dennis MS, Cannon J, Lewis SC. Studies of acute ischemic stroke with proton magnetic resonance spectroscopy: relation between time from onset, neurological deficit, metabolite abnormalities in the infarct, blood flow, and clinical outcome. *Stroke* 1998;29:1618–1624.¶
11. Muñoz Maniega S, Cvorovic V, Chappell FM, et al. Changes in NAA and lactate following ischemic stroke: a serial MR spectroscopic imaging study. *Neurology* 2008;71:1993–1999.

Deleted: 12

Deleted: 13

Deleted: 14

Deleted: 5

Deleted: 6

11. Cvorov V, Marshall I, Armitage PA, et al. MR Diffusion and Perfusion Parameters: Relationship to Metabolites in Acute Ischaemic Stroke. J Neurol Neurosurg Psychiatry Epub 2009 Aug 16.

Deleted:

12. Cvorov V, Wardlaw JM, Marshall I, et al. Associations between diffusion and perfusion parameters, N-acetyl aspartate, and lactate in acute ischemic stroke. Stroke 2009;40:767–772.

13. Parsons MW, Li T, Barber PA, et al. Combined (1)H MR spectroscopy and diffusion-weighted MRI improves the prediction of stroke outcome. Neurology 2000;55:498–505.

14. Wardlaw JM, Marshall I, Wild J, Dennis MS, Cannon J, Lewis SC. Studies of acute ischemic stroke with proton magnetic resonance spectroscopy: relation between time from onset, neurological deficit, metabolite abnormalities in the infarct, blood flow, and clinical outcome. Stroke 1998;29:1618–1624.

15. Parsons MW, Barber PA, Desmond PM, et al. Acute hyperglycemia adversely affects stroke outcome: a magnetic resonance imaging and spectroscopy study. Ann Neurol 2002;52:20–28.

Deleted: 7

16. Pereira AC, Saunders DE, Doyle VL, Bland JM, Howe FA, Griffiths JR. Measurement of initial N-acetyl aspartate concentration by magnetic resonance spectroscopy and initial infarct volume by MRI predicts outcome in patients with middle cerebral artery territory infarction. Stroke 1999;30:1577–1582.

Deleted: 8

17. Klein J, Holler T, Cappel E, Köppen A, Löffelholz K. Release of choline from rat brain under hypoxia: contribution from phospholipase A2 but not from phospholipase D. Brain Res 1993;630:337–340.

Deleted: 9

18. Klein J. Membrane breakdown in acute and chronic neurodegeneration: focus on choline-containing phospholipids. J Neural Transm 2000;107:1027–1063.

19. Li Z, Vance DE. Phosphatidylcholine and choline homeostasis. J Lipid Res 2008;49:1187–1194.

Deleted: 20

20. Muñoz Maniega S, Cvorov V, Armitage PA, Marshall I, Bastin ME, Wardlaw JM. Choline and creatine are not reliable denominators for calculating metabolite ratios in acute ischemic stroke. Stroke 2008;39:2467–2469.

Deleted: 1

21. Schurr A. Lactate, glucose and energy metabolism in the ischemic brain (Review). Int J Mol Med 2002;10:131–136.

22. Frykholm P, Hillered L, Långström B, Persson L, Valtysson J, Enblad P. Relationship between cerebral blood flow and oxygen metabolism, and extracellular glucose and lactate concentrations during middle cerebral artery occlusion and reperfusion: a microdialysis and positron emission tomography study in nonhuman primates. J Neurosurg 2005;102:1076–1084.

23. Schurr A, Payne RS. Lactate, not pyruvate, is neuronal aerobic glycolysis end product: an in vitro electrophysiological study. Neuroscience 2007;147:613–619.

24. Fillenz M. The role of lactate in brain metabolism. Neurochem Int 2005;47:413–417.

25. Muñoz Maniega S, Cvorov V, Chappell FM, et al. Changes in NAA and lactate following ischemic stroke: a serial MR spectroscopic imaging study. Neurology 2008;71:1993–1999.

26. Demougeot C, Bertrand N, Prigent-Tessier A, et al. Reversible loss of N-acetyl-aspartate in rats subjected to long-term focal cerebral ischemia. J Cereb Blood Flow Metab 2003;23:482–489.

27. Demougeot C, Garnier P, Mossiat C, et al. N-Acetylaspartate, a marker of both cellular dysfunction and neuronal loss: its relevance to studies of acute brain injury. *J Neurochem* 2001;77:408–415.
28. Stengel A, Neumann-Haefelin T, Singer OC, et al. Multiple spin-echo spectroscopic imaging for rapid quantitative assessment of N-acetylaspartate and lactate in acute stroke. *Magn Reson Med* 2004;52:228–238.
29. Walker PM, Ben Salem D, Lalande A, Giroud M, Brunotte F. Time course of NAA T2 and ADC(w) in ischaemic stroke patients: 1H MRS imaging and diffusion-weighted MRI. *J Neurol Sci* 2004;220:23–28.
30. Saunders DE, Howe FA, Van Der Boogaart A, McLean MA, Griffiths JR, Brown MM. Continuing ischemic damage after acute middle cerebral artery infarction in humans demonstrated by short-echo proton spectroscopy. *Stroke* 1995;26:1007–1013.
31. Andres RH, Ducray AD, Schlattner U, Wallimann T, Widmer HR. Functions and effects of creatine in the central nervous system. *Brain Res Bull* 2008;76:329–343.
32. Zhu S, Li M, Figueroa BE, et al. Prophylactic creatine administration mediates neuroprotection in cerebral ischemia in mice. *J Neurosci* 2004;24:5909–5912.

Deleted: 22. Schurr A, Payne RS. Lactate, not pyruvate, is neuronal aerobic glycolysis end product: an in vitro electrophysiological study. *Neuroscience* 2007;147:613–619.¶

23. Fillenz M. The role of lactate in brain metabolism. *Neurochem Int* 2005;47:413–417.¶

24. Frykholm P, Hillered L, Långström B, Persson L, Valtysson J, Enblad P. Relationship between cerebral blood flow and oxygen metabolism, and extracellular glucose and lactate concentrations during middle cerebral artery occlusion and reperfusion: a microdialysis and positron emission tomography study in nonhuman primates. *J Neurosurg* 2005;102:1076–1084.¶

25. Demougeot C, Bertrand N, Prigent-Tessier A, et al. Reversible loss of N-acetylaspartate in rats subjected to long-term focal cerebral ischemia. *J Cereb Blood Flow Metab* 2003;23:482–489.¶

26. Demougeot C, Garnier P, Mossiat C, et al. N-Acetylaspartate, a marker of both cellular dysfunction and neuronal loss: its relevance to studies of acute brain injury. *J Neurochem* 2001;77:408–415.¶

27. Stengel A, Neumann-Haefelin T, Singer OC, et al. Multiple spin-echo spectroscopic imaging for rapid quantitative assessment of N-acetylaspartate and lactate in acute stroke. *Magn Reson Med* 2004;52:228–238.¶

28. Walker PM, Ben Salem D, Lalande A, Giroud M, Brunotte F. Time course of NAA T2 and ADC(w) in ischaemic stroke patients: 1H MRS imaging and diffusion-weighted MRI. *J Neurol Sci* 2004;220:23–28.¶

29. Saunders DE, Howe FA, Van Der Boogaart A, McLean MA, Griffiths JR, Brown MM. Continuing ischemic damage after acute middle cerebral artery infarction in humans demonstrated by short-echo proton spectroscopy. *Stroke* 1995;26:1007–1013.¶

30. Andres RH, Ducray AD, Schlattner U, Wallimann T, Widmer HR. Functions and effects of creatine in the central nervous system. *Brain Res Bull* 2008;76:329–343.¶

31. Zhu S, Li M, Figueroa BE, et al. Prophylactic creatine administration mediates neuroprotection in cerebral ischemia in mice. *J Neurosci* 2004;24:5909–5912.

Figure legends:

Figure 1. Examples of ^1H MRS spectra from different brain regions defined on DTI of an acute ischemic stroke patient: lesion core (0400), infarct expansion area (0398), contralateral normal tissue (0561 and 0622).

Figure 2. Example of spectroscopy voxel categories according to the appearance of the brain on DTI and the changes of its appearance on the follow-up DTI. The voxel grid numbering on the follow-up is not consistent with the one on the admission image.

Figure 3. Gradual increase in brain choline concentration (mean of patients' means shown) with DTI infarct "expansion" characteristics ($p < 0.05$).

Figure 4. Brain concentration of metabolites (mean of patients' means shown) in infarct "non-expansion" versus infarct "expansion" voxels (differences were not significant for lactate, NAA and creatine: $p > 0.05$).

Figure 1. Examples of ^1H MRS spectra from different brain regions defined on DTI of an acute ischemic stroke patient: lesion core (0400), infarct expansion area (0398), contralateral normal tissue (0561 and 0622).

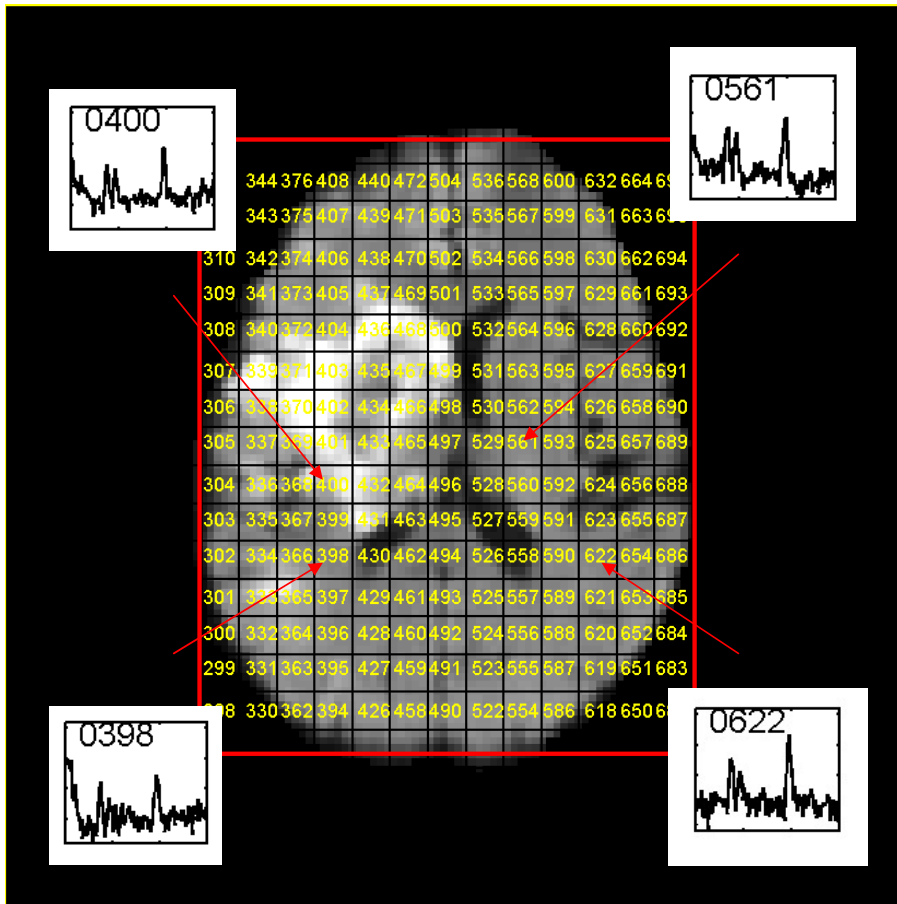

Figure 2.

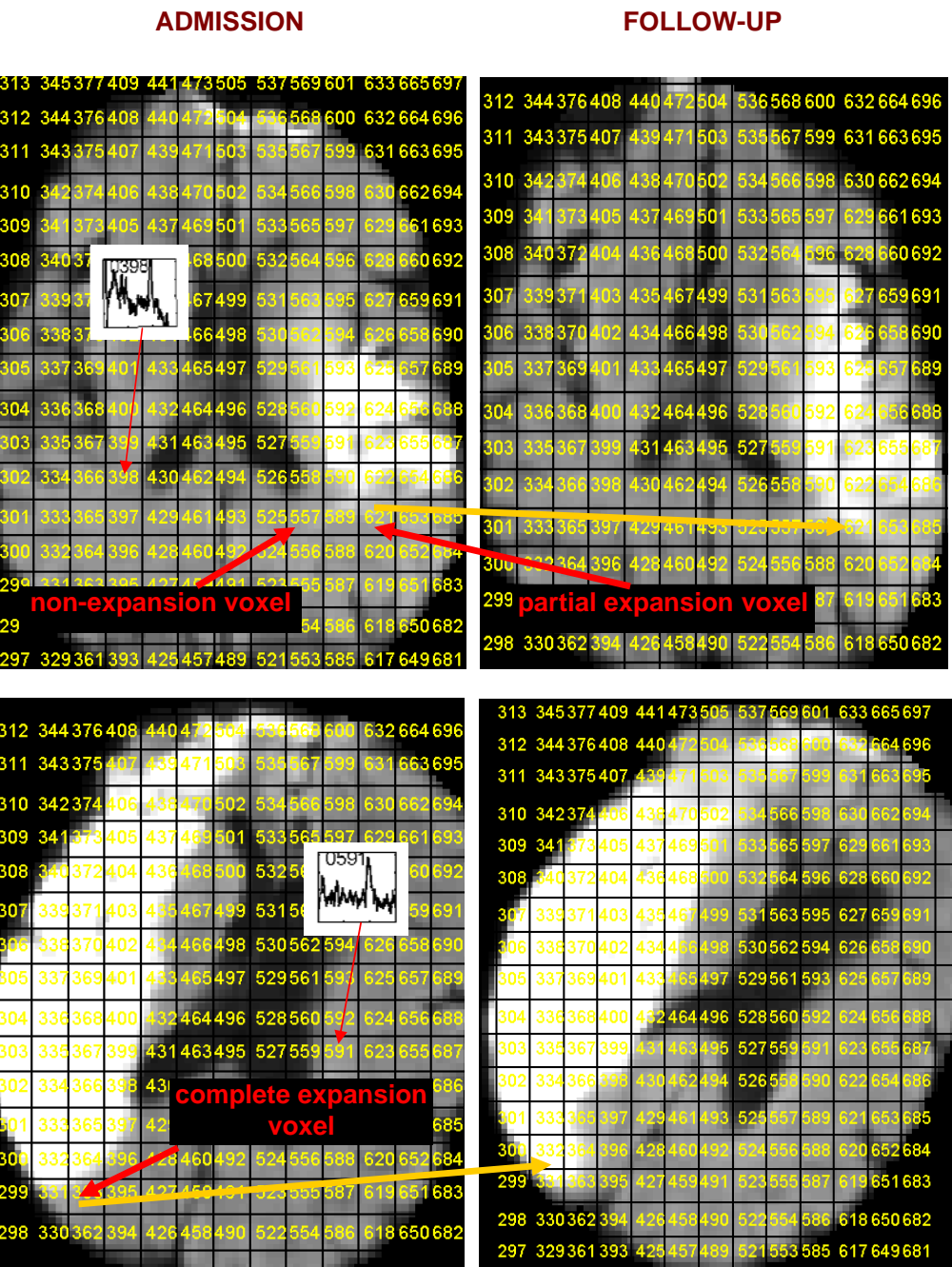

Figure 3. Gradual increase in brain choline concentration (mean of patients' means shown) with DTI infarct "expansion" characteristics ($p < 0.05$).

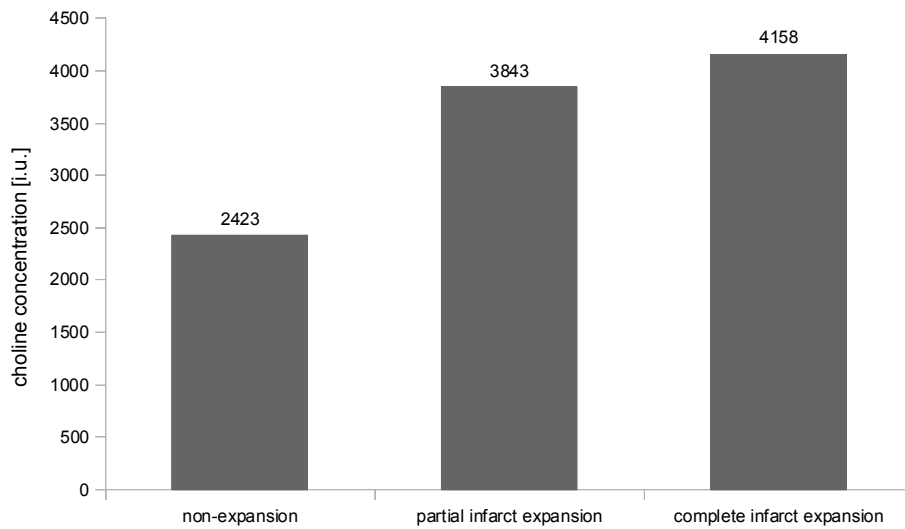

Figure 4. Brain concentration of metabolites (mean of patients' means shown) in infarct “non-expansion” (light columns) versus infarct “expansion” (dark columns) voxels (differences were not significant for lactate, NAA and creatine).

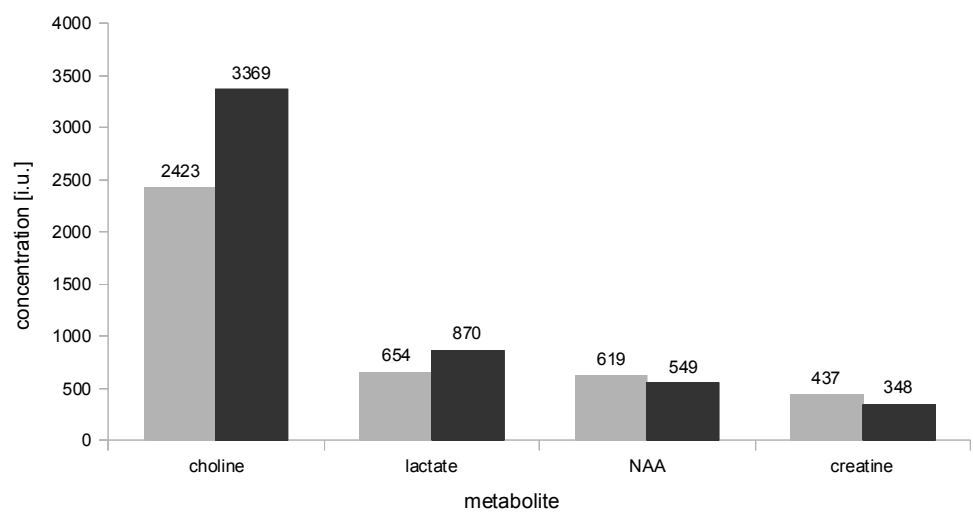

Figure 1. Examples of ^1H MRS spectra from different brain regions defined on DTI of an acute ischemic stroke patient: lesion core (0400), infarct expansion area (0398), contralateral normal tissue (0561 and 0622).

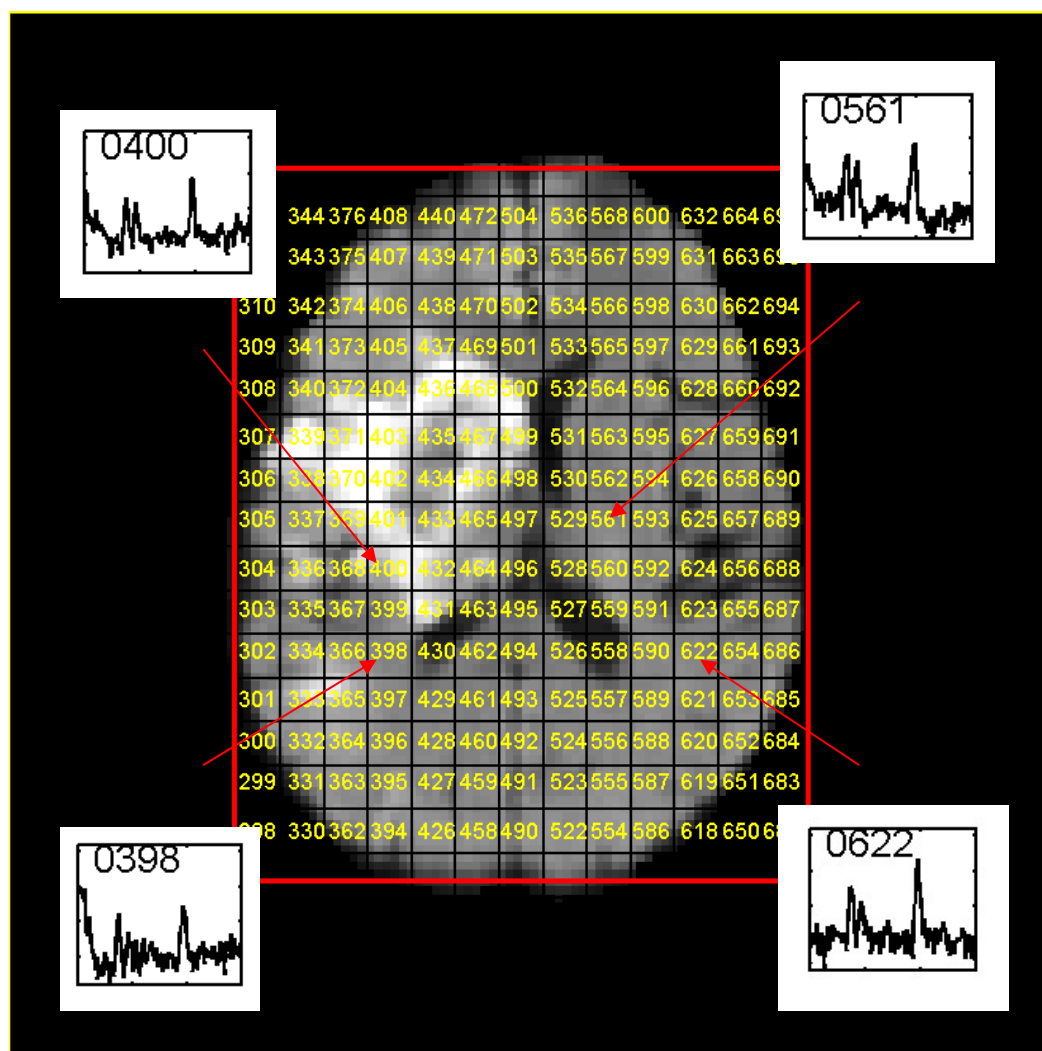

Figure 2.

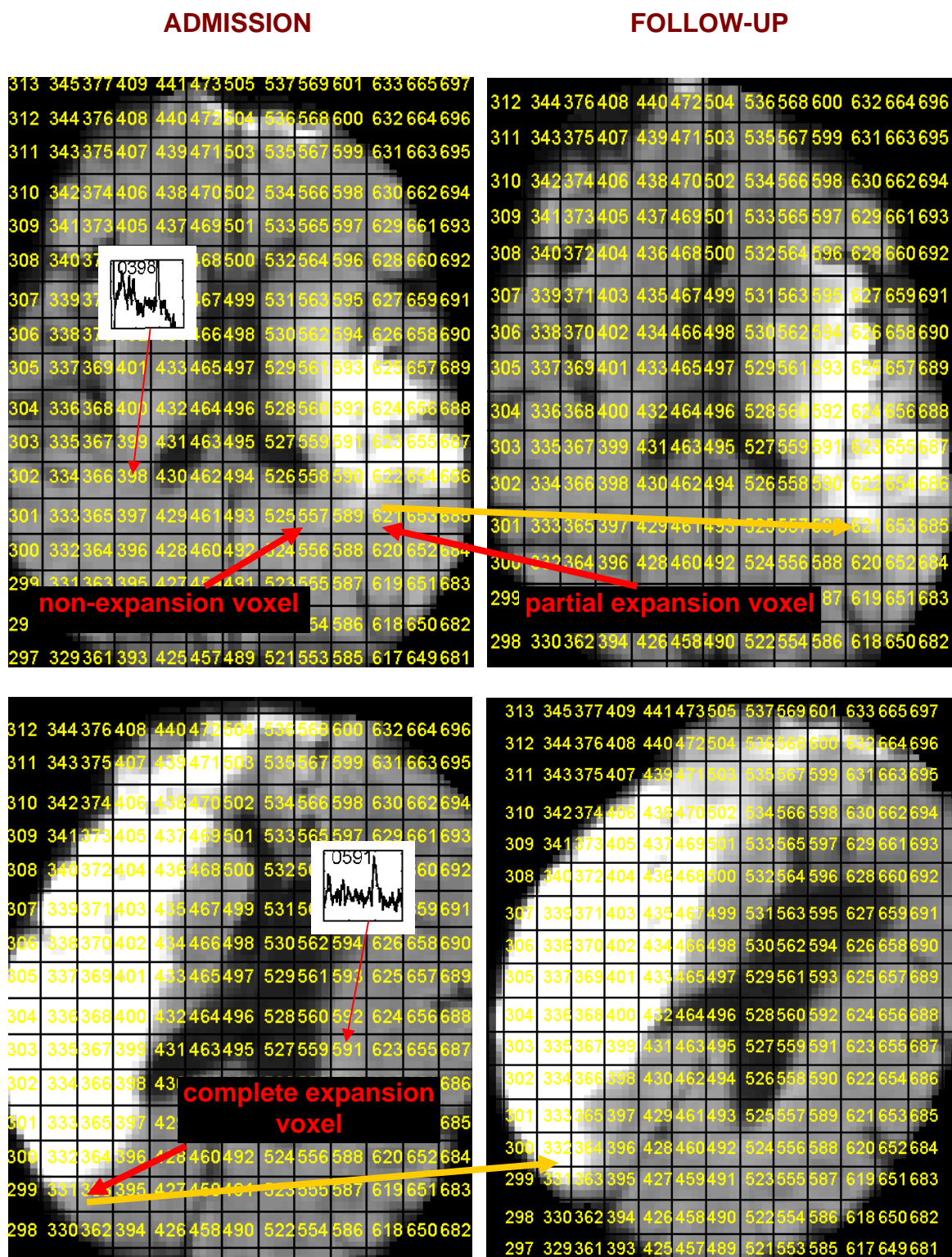

Figure 3. Gradual increase in brain choline concentration (mean of patients' means shown) with DTI infarct "expansion" characteristics ($p < 0.05$).

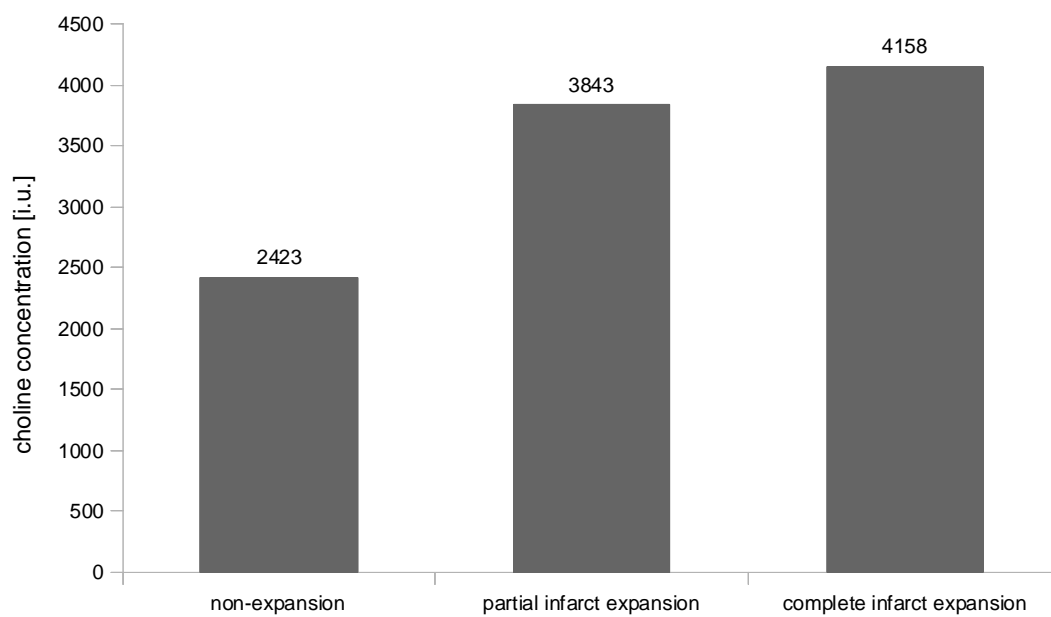

Figure 4. Brain concentration of metabolites (mean of patients' means shown) in infarct "non-expansion" (light columns) versus infarct "expansion" (dark columns) voxels (differences were not significant for lactate, NAA and creatine).

